Pediatric Pancreatic Lymphadenitis Tuberculosis Causing IVC Thrombosis in Syria: A Case Report

Mhd Kutaiba Albuni^{1*}, Ruba Zuhri Yafi², Bana Sabbagh¹, Mazen Al Moubarak³, Lina Khouri⁴

¹Department of internal medicine, Al-Mouwasat University Hospital, Al Mazzeh, Damascus, Syria

²Department of medicine, Damascus university

³Department of surgery, Damascus hospital

⁴Department of pediatrics, Faculty of medicine, Damascus University

ABSTRACT

Background Pancreatic tuberculosis is very rare, mostly due to the antibacterial effects of the pancreatic enzymes. The association of thrombosis and Tb has been reported but that of inferior vena cava thrombosis and pancreatic Tb is extremely rare and has only been reported once. **Case presentation** a case of pancreatic Tuberculosis and IVC thrombosis presented with constitutional symptoms. Ultrasonography and computerized tomography showed a lesion in the head of the pancreas and large lymph mass. Magnetic resonance imaging (MRI) of inferior vena cava (IVC) showed thrombosis in the IVC. Histological examination revealed necrotizing granulomas after a laparotomy. The patient received antituberculosis chemotherapy and low molecular weight heparin. **Conclusion** Tuberculosis could never stop from amazing us and we should always put it in the deferential.

Background

Tuberculosis is a widespread disease, which is encountered in developing countries. Pancreatic and peripancreatic TB is an exceedingly uncommon disease [1], presenting as a hypoechoic mass on ultrasonography and imaging mimicking malignancy [2]. The association of Tb and thrombosis of inferior vena cava (IVC) is extremely rare and has been only reported once [3].

Case Presentation

A 9 years old boy without significant past history was admitted to the pediatric hospital for fatigue, weakness, unmeasured weight loss, night sweats, loss of appetite, generalized abdominal pain, and vomiting. Physical examination revealed pale jaundiced child, and swollen occipital, submandibular and inguinal lymph nodes which move easily, there was also abdominal distension and 39,5C fever. The laboratory test detected low mean corpuscular volume (MCV) anemia with hemoglobin: 7.4 g/dl, WBC count of 19,000/mm³ with 78% of the cells being mature neutrophils, chronic reactive protein (CRP) was 99.5 mg/l. Liver enzymes were: Gamma Glutamyl Transpeptidase (GGT) 1104 U/L, Aspartate AminoTransferase (AST) 262.9

Received date Feb 26th, 2021 ; Accepted date: Jun 10th 2021 **keywords** Pancreas, Tuberculosis, Thrombosis, Inferior vena cava, Case report

Abbreviations TB: Tuberculosis, CT scan: Computed tomography scan, MRI: Magnetic resonance imaging, IVC: Inferior vena cava Correspondence Mhd Kutaiba Albuni

Department of internal medicine,

Al-Mouwasat University Hospital,

Al Mazzeh, Damascus, Syria

Tel 66715422

E-mail kotaiba94@gmail.com

U/L, and Alanine Aminotransferase (ALT) 314.0 U/L. Total Bilirubin (TB) 3.2 mg/dl and Direct Bilirubin (DB) 2.5 mg/dl. Tuberculin skin test (Mantoux tuberculin test) was negative.

Abdominal ultrasound revealed bile duct expansion of 5 cm at the hepatic hilum, hypo-echoic and heterogeneous mass measuring 5 cm in the head of the pancreas and pancreatic duct measuring 2.5 cm with a large amount of fluid in the pelvis, lymph nodes enlargement at the hepatic hilum measuring 3 cm, Upper endoscopy showed a flat, pale mucosa of the duodenum.

The patient underwent computed tomography of the chest and abdomen, which revealed a large lymph mass surrounding the superior mesenteric artery extending to the liver hilum and pancreatic head measuring 5×8 cm. In the left iliac region, there was infiltrating mass to perineum and wall of the intestine. There were signs of thrombosis in IVC and dilation of the biliary duct with a mass on the liver bile duct (Figure 1). Moreover, magnetic resonance imaging (MRI) of the abdomen shows a large lymph mass surrounding superior mesenteric artery extending to the liver hilum and pancreatic head (Figure 2), next we did magnetic resonance angiography of inferior vena cava (IVC) showed thrombosis in the IVC starts above renal vein and down to the pelvis (Figure 3).

The patient underwent an exploratory laparotomy and we took biopsies from the head, the body of pancreas, and mesenteric lymph nodes. Microscopically, there were necrotizing granulomas consistent with TB in the body of the pancreas, nonspecific pancreatitis, and granulomatous lymphadenitis compatible with TB in mesenteric lymph nodes. TB treatment was started in addition to low molecular weight heparin (Clexane).

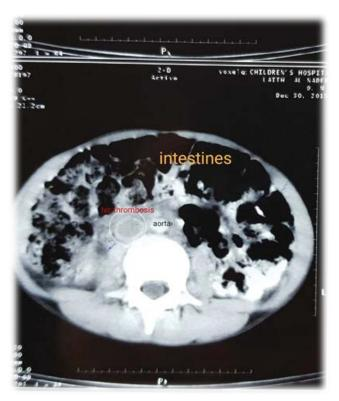

Figure 1. CT scan of the abdomen shows signs of the thrombosis in the IVC.

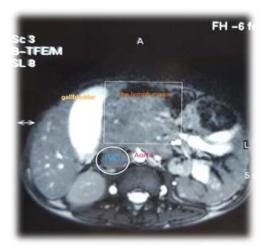

Figure 2. MRI of the abdomen shows a large lymph mass extending to liver hilum and pancreatic head.

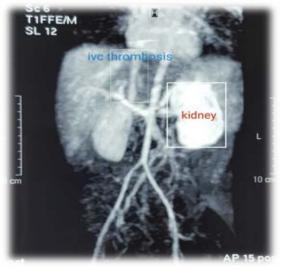

Figure 3. MR angiography of the IVC shows thrombosis in the IVC starts above renal vein and down to the pelvis.

Discussion and Conclusion

TB continues to load a huge burden on health in the Middle East with an incidence of 115 per 1000000(4). Abdominal Tuberusclrosis is the most common extrapulmonary manifestation that includes a variety of intraabdominal organs like intestines, gastro duodenal, liver, biliary tract, spleen, and pancreas [5]. Pancreatic TB with or without lymph nodes involvement is a rare phenomenon, as it accounts only for 4.7% of all locations [1]. This rare occurrence of pancreatic TB is mostly attributed to the antibacterial effects of pancreatic lipases, and deoxyribonucleases [2].

Pancreatic TB presents with a variety of symptoms such as anorexia, weight loss, night sweat, fever, and obstructive jaundice [2, 5]. The vague presentation can cause confusion as it can mimic the classic scenario of cancer [2], In a study from Bangladesh, five of the 60 patients who had unresectable pancreatic cancer and underwent further evaluation for pancreatic malignancy were found to have pancreatic tuberculosis (5). The differential diagnosis may also include pancreatic cystic neoplasms, chronic pancreatitis, and autoimmune pancreatitis [5].

In general, the diagnosis of pancreatic TB requires a high degree of suspicion but being in an endemic area of TB like Syria usually puts TB in the differential diagnosis. The first step in approaching our patient was to do an abdominal ultrasound that revealed a hypoechoic lesion which is the most common finding in pancreatic TB(5), next we did a computed tomography of the chest and abdomen that showed beside the pancreatic lesion a large lymph mass surrounding the superior mesenteric artery extending to the liver hilum and pancreatic head. Although there are no definitive features of pancreatic TB on CT scan(5), This presence of peripancreatic adenopathies made us think more of a TB origin of this lesion, therefore the patient underwent a laparotomy and the histological examination of the pancreatic lesion and the lymph nodes showed necrotizing granulomas. The presence of granulomas is the most common histological finding in TB, on the other hand, the presence of positive AFB and culture was relatively low, and the use of RT-PCR was not yet well established to exclude TB(5), thus we initiated a trial of antituberculosis therapy, and the patient responded clinically wich supported our diagnosis. TB now is considered an independent risk factor for venous thrombosis. In the MEDENOX study, patients with TB were found to have a greater risk of venous thromboembolism, with an odds ratio of 1.62 [6].

Several case reports mentioned an association between TB and venous thrombosis [7, 8], However, that of pancreatic TB and inferior vena cava thrombosis is extraordinary, and has been only reported once [3]. The exact mechanism of thrombosis and TB has not yet established, one hypothesis suggests the role of proinflammatory cytokines (interleukin 1, interleukin 6, tumor necrosis factor α) [9], another hypothesis says that thrombosis originate from local factors like compression from neighboring adenopathies [10].

Conflicts of Interest

All named authors hereby declare that they have no conflicts of interest to disclose.

REFERENCES

- 1. Uygur-Bayramiçli O, Dabak G, Dabak R. A clinical dilemma: Abdominal tuberculosis. World J Gastroenterol. 2003; 9:1098. [PMID: 12717865].
- 2. Nagar AM, Raut AA, Morani AC, Sanghvi DA, Desai CS, Thapar V. Pancreatic tuberculosis: a clinical and imaging review of 32 cases. J Comput Assist Tomogr. 2009; 33:136-41. [PMID: 19188801].
- 3. Laamrani F, Dafiri R. A rare pediatric case of pancreatic tuberculosis with veinous thrombosis. Diagn Interv Imaging. 2014; 95:455-6. [PMID: 24560356].
- 4. WHO. GLOBAL TUBERCULOSIS REPORT 2019. Geneva.
- 5. Sharma V, Rana SS, Kumar A, Bhasin DK. Pancreatic tuberculosis. J Gastroenterol Hepatol. 2016; 31:310-8. [PMID: 26414325].
- 6. Alikhan R, Cohen AT, Combe S, Samama MM, Desjardins L, Eldor A, et al. Risk factors for venous thromboembolism in hospitalized patients with acute medical illness: Analysis of the MEDENOX Study. 2004; 164:963-8. [PMID: 15136304].
- 7. Fullerton D, Shrivastava A, Munavvar M, Jain S, Howells J, Macdowall P. Pulmonary tuberculosis presenting with central retinal vein occlusion. Br J Ophthalmol. 2007; 91:1714-5. [PMID: 18024819].
- 8. Gogna A, Grover SB, Arun S, Saluja S. Isolated hepatic inferior vena cava thrombosis in a case of tuberculosis. Indian Academy of Clinical Medicine. 2004; 5:267.
- 9. Hussain R, Shiratsuchi H, Phillips M, Ellner J, Wallis RJ. Opsonizing antibodies (IgG1) up-regulate monocyte proinflammatory cytokines tumour necrosis factor-alpha (TNF- α) and IL-6 but not anti-inflammatory cytokine IL-10 in mycobacterial antigen-stimulated monocytesimplications for pathogenesis. Clin Exp Immunol. 2001; 123:210-8. [PMID: 11207650].
- 10. Gogna A, Pradhan G, Sinha R, Gupta B. Tuberculosis presenting as deep vein thrombosis. Postgrad Med J. 1999; 75:104-6. [PMID: 10448473].